

International Journal of TROPICAL DISEASE & Health

43(21): 9-14, 2022; Article no.IJTDH.93088 ISSN: 2278–1005, NLM ID: 101632866

# Actinomycetoma: An Unusual Case and Literature Review

# L. Sanchitha <sup>a\*</sup>, Ramesh Bhat <sup>a</sup>, Myfanwy D. Souza <sup>a</sup>, Sukumar Dandekeri <sup>a</sup>, Jyothi Jayaraman <sup>a</sup> and Michelle S. Fernandes <sup>a</sup>

<sup>a</sup> Father Muller Medical College, Kankandy, Mangalore 575002, Karnataka, India.

#### Authors' contributions

This work was carried out in collaboration among all authors. All authors read and approved the final manuscript.

Article Information

DOI: 10.9734/IJTDH/2022/v43i211358

**Open Peer Review History:** 

This journal follows the Advanced Open Peer Review policy. Identity of the Reviewers, Editor(s) and additional Reviewers, peer review comments, different versions of the manuscript, comments of the editors, etc are available here: https://www.sdiarticle5.com/review-history/93088

Case Study

Received 26 August 2022 Accepted 28 October 2022 Published 02 November 2022

# ABSTRACT

In the current era of modern medicine, neglected tropical disorders though rare, still remain a cause of significant morbidity in the sufferers. Actinomycetoma is one such disease commonly seen in the rural population of the tropical countries. Due to the presence of other infectious diseases with similar presentation and low yield on cultures, there may be a delay in correct diagnosis and treatment in resource poor settings. We present a 35 year old male patient who came with complaints of raised lesions over his neck. He had been treated with antitubercular drugs for the same, despite which the lesions had persisted. Based on clues from histopathological and clinical features, we diagnosed him with Actinomycetoma. He was started on the welsh regimen and he showed excellent response. This case becomes a rare vignette due to the uncommon site of presentation of mycetoma.

**Conclusion:** Neglected tropical diseases are not to be neglected. Relevant investigations have to be done to rule out their possibility, especially in tropical countries where they are still a burden.

Keywords: Mycetoma; actinomyectoma; nocardia; neglected tropical diseases.

\*Corresponding author: Email: lazar7alphonse@gmail.com;

#### **1. INTRODUCTION**

Mycetoma, translating to "fungal tumor" in Greek is a chronic granulomatous infection of the dermis and subcutaneous tissue, rarely extending to the muscles and bone [1].

Descriptions of this disease dates back to ancient times and it was Dr John Gill who first described this entity as Madura foot in "the Indian army medical reports", 1842 [2].

Mycetoma is endemic in tropical and subtropical countries.

The foot is the most common site affected, followed by the hands, trunk and scalp. Mycetoma is characterized by a triad composed of painless swelling, discharging sinuses and presence of granules [3]. Mycetoma involving the head and neck region is rare with previous studies quoting incidences ranging between 0.9 to 3% [4].

Herein, we report a case of Gill's fungal tumor presenting at a very rare site- the neck.

#### 2. CASE PRESENTATIONS

A 35 year old male patient, hailing from Chikmagalur, South India presented to us with complaints of multiple raised lesions over the back of his neck since 3 years.

The lesions were painless, but were associated with discharging sinuses. These lesions had initially been diagnosed as Acne keloidalis nuchae by a Dermatologist and treated for the same. However, the lesions did not improve.

Simultaneously, He had suffered a significant weight loss of about 25 kgs over a period of one and a half years, which was accompanied by fever with evening rise of temperature and localized swelling over the neck.

He was suspected to have Cutaneous Tuberculosis and an MRI was done after consultation with a Neurologist.

The MRI revealed an infiltrative process, osteomyelitis and a small right Occipital lobe abscess. Patient was then started on Anti-Tubercular drugs, which he had consumed for about 18 months, despite which the lesions had persisted.

The patient was a known Diabetic on medications since 4 years and had been disabled by Polio when he was young.

He does not give any history of trauma to the neck prior to the onset the lesions.

On clinical examination, a diffuse boggy swelling was noted over the nape of the neck with multiple skin colored firm papules and nodules with few active sinuses overlying it. There were few areas of scar tissue and puckering noted as well (Fig.1a and 1b).

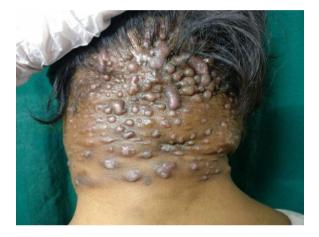

Fig. 1a. Showing multiple skin coloured papules and nodules over the nape of the neck

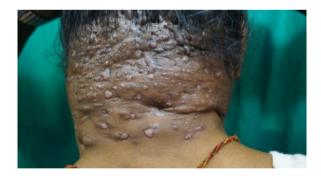

#### Fig. 1b. Papules and nodules with areas of puckering noted over the posterior aspect of neck

Preliminary blood investigations showed anemia and a raised ESR. Koh mount and swab for culture were sent, which did not yield any diagnostic clues.

Further, skin biopsy was done which showed the presence of large grains in the dermis with the classical eosinophilic radiating spicules- the Splendore Hoeppli phenomenon (Fig. 2a and

2b). The colonies were seen to be surrounded by histiocytes, occasional multinucleated giant cells and dense suppurative inflammation forming granuloma (Fig. 3).

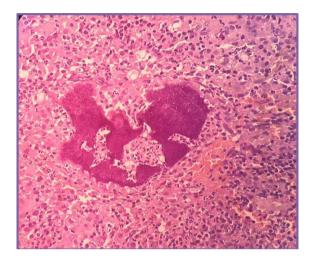

Fig. 2a. Histopathological examination showing large grains in the dermis with the classical eosinophilic radiating spicules- the Splendore Hoeppli, in turn surrounded by inflammatory cells forming a granuloma

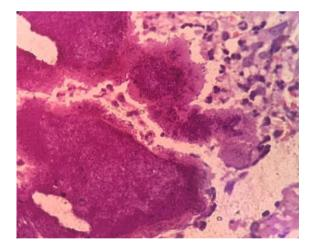

Fig. 2b. Zoomed in view of the Splendore Hoeppli phenomenon

Gram stain, Gomori methenamine silver stain (Fig 4) and Periodic acid stiff stain were negative.

Based on the clinical features, site of the lesions and the classical histopathological finding of the Splendore Hoeppli phenomenon we diagnosed this case as Actinomycetoma.

Mycetoma over the extra pedal sites like neck, trunk and abdomen are known to be caused by

Nocardia [4] and hence,we concluded it to be Actinomycotic Mycetoma caused by the Nocardia species.

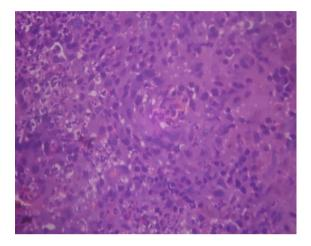

Fig. 3. Histopathological examination showing histiocytes and multinucleated giant cells which comprise the granuloma.

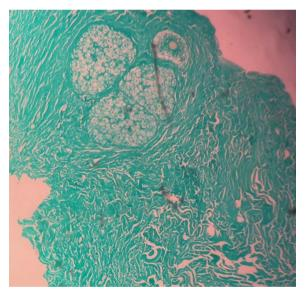

Fig. 4. Gomori methenamine silver stainnegative for fungal elements

Patient was treated with the Welsh regimen consisting of 3 cycles of Injection Amikacin 250 mg Q12h for 2 weeks with an interval of 2 weeks between each cycle and oral Trimethoprim Sulphamethoxazole for about a year.

He showed excellent improvement with resolution of lesions (Fig. 5a and 5b) and is currently doing well without any recurrence.

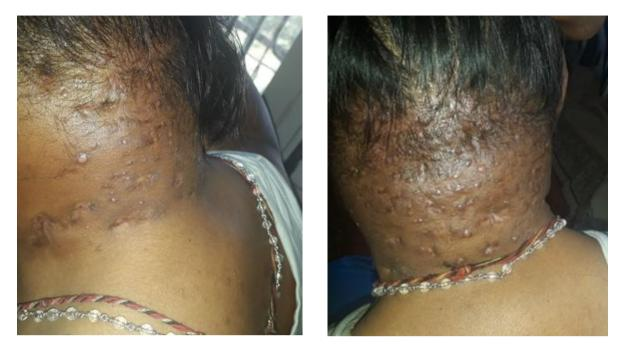

Fig. 5a and 5b showing resolution of lesions

#### 3. DISCUSSION

The advent of modern medicine has paved the way for a reduction in the burden of infectious diseases. However, in countries like India, tropical diseases are still a cause of significant morbidity.

Mycetoma is one among these neglected tropical diseases. It is more common in the mycetoma belt region lying between 15°S and 30°N of the equator. Sudan is considered as the hotspot for mycetoma and India also has a prevalence higher than average [4].

As the name madura foot suggests, extremities are the commonest sites involved and the incidence of mycetoma of the neck region is very rare as evidenced by its paucity of data in medical literature.

Lynch in 1964 reported about 1860 mycetoma patients and of these only 18 patients (0.96%) had head and neck mycetoma. Mahgoub in 1977 reported an incidence of 3% of head and neck mycetoma . In 1986, Gumaa and her associates reported 15 out 400 patients with mycetoma (3.75%) involving the head and neck region [4,5].

Poor hygiene, low socioeconomic conditions, insufficient nutrition comprise the risk factors for the disease.

The painless nature of the disease delays the diagnosis, worsening the quality of life of the patients.

History of trauma is an important predisposing factor but was absent in this case. A study conducted at the Mycetoma research center reported a prior history of trauma only in about 28 percent of the cases [5].

It can present in two forms i.e., Actinomycetoma, caused by bacteria, which is predominant in the South and Central America, and Eumycetoma caused by fungi, which is more common in Africa [6].

Actinomycetoma is caused by filamentous bacteria, they can be anaerobic agents like Actinomyces israelii or by aerobic agents like Nocardia brasiliensis, N. asteroides, Actinomadura madurae, A. pelletieri .Nocardia brasiliensis is found to be the commonest causative agent and is also implicated in extrapedal mycetoma [4,7].

Adult males aged between 30 to 50 years are commonly affected, especially those involved in agricultural or farming activities, as the causative organisms are commonly found in the soil from where direct inoculation can occur [7].

After the inoculation of the organism, papules and nodules can form at the site and infection results. Deeper spread of the infection can involve the subcutaneous tissue which is manifested by swelling and eventual formation of purulent draining sinuses. The exudate is composed of the characteristic grains, representing clusters of bacterial and fungal structures called "grains" or druses [1,3].

Mycological and bacterial examination are crucial for the diagnosis, as treatment varies based on the type of mycetoma.

Specimen for examination of grains can be collected by scraping the walls of the sinuses, sampling a tissue biopsy, overnight application of saline dressings over the swelling and aspiration of grains from an unopened sinus tract [8].

The grains extracted are subject to direct clinical examination, microscopy and culture to make a definitive diagnosis.

Gram staining shows gram positive filamentous bacteria.

On histopathological examination suppurative granulomas are noted surrounding the characteristic grains- composed of neutrophilic infiltrate, surrounded by palisading histiocytes and a mixed inflammatory infiltrate comprising lymphocytes, plasma cells, eosinophils, and macrophages [8].

In Actinomycetoma- aggregates of septate and branched, radially arranged broad, pink filaments are seen, these filaments are involved in forming antigen-antibody complexes giving rise to an eosinophilic fringe which comprises the splendorre hoeppli phenomenon and is a classical sign [7].

Deep fungal infections are notorious for their low culture yields. Culture and staining methods did not yield any diagnostic clues in our patient.

However, the grains with Splendorre hoeppli phenomenon was noted.

Ultrasound can be used to differentiate mycetoma from other subcutaneous masses. Grains are visualized as sharp hyper-reflective echoes, probably caused by the grain's cement substance. In Eumycetoma, cavities are seen with or without acoustic enhancement.

In Actinomycetoma, the grains are not very distinct because of their smaller size, absence of cement, and they can be found at the bottom of cavities.

The extent of the lesion can be clearly defined by ultrasound, and this is helpful for planning surgical procedures [8].

In endemic regions, those patients who present with a painless subcutaneous mass studded with sinuses are considered as mycetoma until proved otherwise. The other differential diagnosis of mycetoma consists of Tuberculosis, Sporotrichosis, Botryomycosis, Phaeohyphomycosis and Paracoccidioidomycosis [8].

Molecular methods like 16S rRNA gene sequencing studies, PCR coupled with restriction acid nuclease analyses of PCR products, PCRrandomly amplified polymorphic DNA fingerprinting, and Curie-point pyrolysis mass spectrometry can be used.

These tests provide accurate classification. However, these procedures are not available in resource poor countries where mycetoma is commonly seen [8].

Treatment of mycetoma is difficult but Actinomycetoma is the lesser evil. Treatment with multiple agents is preferred to prevent resistance.

Drugs like Cotrimoxazole, Dapsone, Streptomycin, Trimethoprim (TMP), Rifampicin, and Amoxicillin-Clavulanic acid combination have been found to be effective.

Injection Amikacin in combination with TMP-SMX called as the Welsh regimen, shows excellent cure rate and has been used successfully in many of our previous patients [9].

The regimen comprises cyclical dosing of amikacin 15 mg/kg/day, in two divided doses in cycles of 21 days for 1–3 cycles with intervals of 15 days between cycles combined with Cotrimoxazole [10].

This was the regimen used in our patient and it resulted in complete resolution.

# 4. CONCLUSION

This rare case of Actinomycetoma over the neck, giving a lumpy, bumpy, oozy scarry scary appearance, emphasizes the need for a high index of suspicion of mycetoma, one of the neglected tropical diseases when patients present with lumps and discharging sinuses irrespective of site, especially when hailing from a tropical country. However, it is important to keep in mind other infections which can manifest with similar features, therefore, thorough investigation is key.

This case also stands as evidence for the notoriously low yield of growth of mycetoma causing organisms on culture.

This patient had been disabled by polio, another debilitating tropical disease and hence this draws attention to the fact that tropical diseases though rare are still prevalent and are still a cause of reduced quality of life in people living in these countries.

# CONSENT

As per international standard or university standard, patient(s) written consent has been collected and preserved by the author(s).

# ETHICAL APPROVAL

As per international standard or university standard written ethical approval has been collected and preserved by the author(s).

### **COMPETING INTERESTS**

Authors have declared that no competing interests exist.

# REFERENCES

1. Gupta S, Jain K, Parmar C, Shah P, Raval RC. Mycetoma: Nonvenereal perineal

lesions. Indian J Sex Transm Dis AIDS. 2010;31:39-41.

- 2. Hay RJ. Mycetoma A history of the first contributions to the description of the disease and its pathogenesis. Trans R Soc Trop Med Hyg. 2021;115(4):283-6.
- 3. Verma P, Jha A. Mycetoma: Reviewing a neglected disease. Clin Exp Dermatol. 2019;123-29.
- 4. Lynch JB. Mycetoma in the Sudan. Ann R Coll Surg Engl. 1964;35: 319–40.
- Fahal A, Mahgoub el S, El Hassan AM, Jacoub AO, Hassan D. Head and neck mycetoma: the mycetoma research centre experience. PLoS Negl Trop Dis. 2015;9:0003587.
- Van de Sande WW. Global burden of human mycetoma: A systematic review and meta-analysis. PLoS Negl Trop Dis. 2013;7:2550.
- Reis CMS, Reis-Filho EGM. Mycetomas: An epidemiological, etiological, clinical, laboratory and therapeutic review. An Bras Dermatol. 2018;93(1):8-18.
- Zijlstra EE, van de Sande WWJ, Welsh O, Mahgoub ES, Goodfellow M, Fahal AH. Mycetoma: A unique neglected tropical disease. Lancet Infect Dis. 2016;16:100-12.
- Bhat RM, Monteiro RC, Bala N, Dandakeri S, Martis J, Kamath GH et al. Subcutaneous mycoses in coastal Karnataka in South India. Int J Dermatol. 2016;55:70-8.
- 10. Relhan V, Mahajan K, Agarwal P, Garg VK. Mycetoma: An update. Indian J Dermatol. 2017;62:332-40.

© 2022 Sanchitha et al.; This is an Open Access article distributed under the terms of the Creative Commons Attribution License (http://creativecommons.org/licenses/by/4.0), which permits unrestricted use, distribution, and reproduction in any medium, provided the original work is properly cited.

> Peer-review history: The peer review history for this paper can be accessed here: https://www.sdiarticle5.com/review-history/93088