

Journal of Advances in Medicine and Medical Research

Volume 35, Issue 19, Page 251-256, 2023; Article no.JAMMR.103198 ISSN: 2456-8899 (Past name: British Journal of Medicine and Medical Research, Past ISSN: 2231-0614, NLM ID: 101570965)

Malignant Melanoma Metastasis to Bone Marrow: A Rare Case Report

Madhu Kumari ^{a++*}, Sandhya Kumari Sinha ^{a#}, Punam Prasad Bhadani ^{a†}, Avinash Singh ^{a++} and Tanya Prasad ^{a++}

^a AIIMS Patna, India.

Authors' contributions

This work was carried out in collaboration among all authors. All authors read and approved the final manuscript.

Article Information

DOI: 10.9734/JAMMR/2023/v35i195157

Open Peer Review History:

This journal follows the Advanced Open Peer Review policy. Identity of the Reviewers, Editor(s) and additional Reviewers, peer review comments, different versions of the manuscript, comments of the editors, etc are available here: https://www.sdiarticle5.com/review-history/103198

Case Report

Received: 26/05/2023 Accepted: 29/07/2023 Published: 04/08/2023

ABSTRACT

Malignant melanoma is an aggressive neoplasm, its metastasis to bone marrow is rare phenomenon. Here, we are presenting a case of metastatic malignant melanoma to bone marrow with unknown primary in 40 years old patient along with review of literature. This case is diagnosed as metastatic malignant melanoma in bone marrow aspirate and biopsy specimen first. Diagnosis was done on the basis of classical histological features and with the help of immunohistochemistry. Radiological investigations were done to know primary site. Multiple metastasis in liver and vertebra were also identified. USG guided fine needle aspiration cytology of liver and biopsy of vertebral lesion were also performed, which confirms the diagnosis of malignant melanoma metastasis. In our case, patient died within one month after diagnosis. Early diagnosis

⁺⁺ Assistant Professor;

[#] Senior Resident;

[†] Professor and HOD:

^{*}Corresponding author: E-mail: dr.madhu11155@aiimspatna.org;

J. Adv. Med. Med. Res., vol. 35, no. 19, pp. 251-256, 2023

of metastatic malignant melanoma will help clinicians to better understanding of course of disease, so they can provide best possible patient care and management. Clinicians must be aware of progression of disease, clinical manifestations of metastatic malignant melanoma.

Keywords: Malignant melanoma; metastasis; bone marrow; HMB45.

1. INTRODUCTION

Malignant melanoma is an aggressive neoplasm, which holds to be 1-3% of all malignancies and represents 1% of skin malignancies. Involvement of bone marrow has been seen in many non hematological malignancies and is believed to be an independent poor prognostic factor. Despite its propensity for distant metastases, metastasis of melanoma to bone marrow is even rarer and accounts for 5-7% of all malignant cases [1]. Draining lymph nodes are primary metastatic site for malignant melanoma, however it ultimately metastasizes to distant visceral sites. Most frequently involved organ through distant metastasis is lung followed by brain, liver, bone marrow and intestine [2]. Adjacent skin can also get involved occasionally. 5-15% of malignant melanoma cases are diagnosed without any known primary tumour, in these cases it was presumed that primary tumour has been subsided [3-5]. In literature, there are many case reports of metastatic malignant melanomas with known primary site are registered, but without that is very rare [6-8].

Here, we report a rare case of metastatic malignant melanoma to bone marrow with unknown primary in 40 years old patient along with review of literature. This case is diagnosed as metastatic malignant melanoma in bone marrow aspirate and biopsy specimen first. After that, other investigations including radiological investigations were done to know primary site. After radiology, Multiple metastasis including in liver and vertebra also identified in this patient. USG guided fine needle aspiration cytology of liver and biopsy of vertebral lesion were also performed, which confirms the diagnosis of malignant melanoma metastasis.

2. PRESENTATION of CASE

A 40 years old male presented in medicine outdoor with clinical history of pain in chest and back for 6 months and for that he has taken local treatment. On examination, patient was febrile, pale, ill looking without any lymphadenopathy. Symptomatic treatment was given to patient and advised for blood examinations. Hematological examination revealed severe anemia and thrombocytopenia. Complete hemogram findings follows; were as haemoglobin 7.4gm/ dl, white blood cells 6.03X 10^3 /µL and platelets 50x 10^3 /µL. Peripheral blood smear shows leukoerythroblastic blood picture, RBCs shows reduced RBC density, mild anisopoikilocytosis with presence of microcytes, tear drop cells and few nucleated RBCs (2/100 WBCs). Mild left shift with differential of 06% metamyelocytes, myelocytes, 10% 67% polymorphs, 12% lymphocytes, 2% monocytes, 3% eosinophils. Platelets were reduced on blood smear. Patient did not respond to hematinics and cytopenias worsened over time.

Bone marrow aspiration vielded no particles, but trails were cellular and showed infiltration of atypical cells replacing the normal marrow elements. These atypical cells were arranged in small clusters as well as scattered singly. These abnormal cells are large having round to mildly irregular nuclei with coarse chromatin, one to two prominent macronucleoli and moderate amount of cytoplasm. Cytoplasm having coarse clump of black pigment and vacuolations [Fig. 1]. Occasional interspersed erythroid and myeloid precursors were present. But no megakaryocytes were seen. Infiltration by pigmented atypical cells in bone marrow favouring metastatic malignant melanoma was conveyed. Trephine biopsy showed marked suppression of normal hematopoietic elements and are replaced by diffuse infiltrate of pleomorphic, loosely cohesive vesicular malignant cells having nuclear chromatin and distinct nucleoli. Cytoplasm shows coarse black pigment in tumour cells obscuring the nuclear morphology [Figs. 2-3]. IHC staining on trephine biopsy showed that tumour cells positive for HMB 45 [Fig. 4]. Definitive report of bone marrow metastasis of malignant melanoma was given with a advice to look for primary site.

Ultrasonography of thorax shows an ill defined heterogeneously echogenic lesion with internal hypoechos area at left part of sternum at 2- 4 intercostal space intending into anterior mediastinum, abutting the arch of aorta with peripheral vascularity of approx size 2x 3.6cm. Features suggestive of metastatic lesion in mediastinum. CECT thorax-abdomen-pelvis Kumari et al.; J. Adv. Med. Med. Res., vol. 35, no. 19, pp. 251-256, 2023; Article no.JAMMR.103198

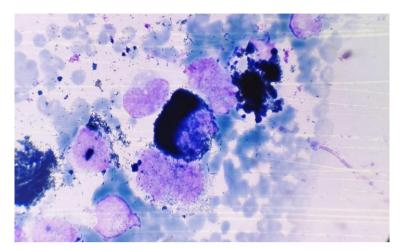

Fig. 1. Bone marrow aspiration shows presence of pigmented large cells (40x)

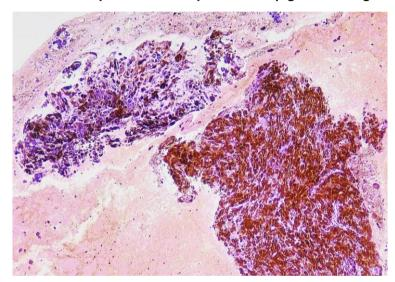

Fig. 2. Bone marrow biopsy shows sheets and nests of pigmented large cells replacing hematopoietic elements (10x)

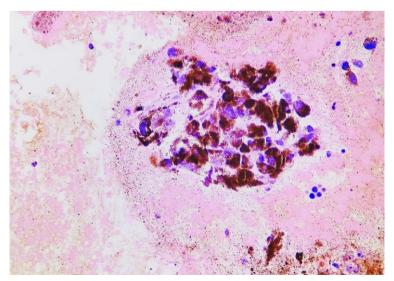

Fig. 3. Bone marrow biopsy shows clusters of large pigmented cells (40x)

Kumari et al.; J. Adv. Med. Med. Res., vol. 35, no. 19, pp. 251-256, 2023; Article no.JAMMR.103198

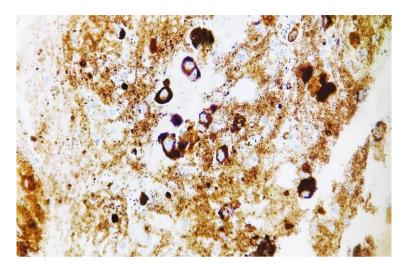

Fig. 4. Pigmented cells show strong positivity for HMB45 (40x)

shows a well defined hyper and hypodense lesion in bilateral lobes of liver measuring 3.3x 3.4x3.5 cm. Heterogeneous enhancing infiltrating paraspinal and retroperitoneal mass of size 4.6x 6.0x 8 cm were identified. This mass infiltrates right psoas muscle abutting right renal vein and artery. Multiple lytic lesions in all vertebral bodies, iliac bones, sacrum, coccyx, multiple ribs suggestive of metastasis. USG guided FNA from liver mass shows atypical cells scattered singly and small clusters. These atypical cells show moderate nuclear pleomorphism, hyperchromatic nuclei, prominent 1-2 nucleoli and variable amount of cytoplasm. Background shows benign hepatocytes.

Cytomorphological features were suspicion for malignant pathology. USG guided biopsy from paraspinal mass was also performed. Histomorphological features were suggestive of metastatic malignant melanoma, showed pigmented cells arranged in nests and scattered singly. Cells having high N:C ratio, prominent eosinophilic nucleoli and moderate amount of cytoplasm. Some cells show dense pigmentation obscuring the nuclear details.

Serological markers like CA19.9, AFP were within normal limits. LDH was markedly raised (1120 U/L).

No any previous history of skin lesion, neoplastic lesion or surgery was done. No past exposure to UV light, organic dye or occupational history found . lastly no primary site could be identified and refer for chemotherapy. During follow up, patient died within one month due to multiple metastasis and late presentation to this hospital.

3. DISCUSSION

Malignant melanoma is a malignant tumor originating mostly from melanocytes present in skin and other pigmented cells . It can also occur mucous membrane. eves. in ears. gastrointestinal tract and leptomeninges. Bone marrow infiltration by malignant melanoma cells are reported in approximately 5-7% of the patients; including approximately 45% cases those are reported on autopsy as an evidence of metastasis [9]. There were male predominance in most of the reported cases. In hematological investigations Anemia was the most common finding noted followed by pancytopenia and thrombocytopenia. Leukoerythroblastic blood picture is also observed in most of the cases. In many case reports, patient lost the follow up or died despite taking chemotherapy. In our case, patient also expired due to advanced disease and multiple metastasis. Savage et al. [10] gave an account of total 97 cases of malignant melanoma, out of which they reported 5.4% cases show marrow involvement. Spiller et al. [11] described a rare case of metastatic malignant melanoma with giant congenital nevus in a child. However, primary locus was not showing any histological features suggesting malignant transformation in nevus [7-8]. Bhagwati et al. [8] discussed a case where patient had history of exposure to UV light along with organic dyes since childhood. In our case we didn't get any past history of any exposure or organic dyes. Usually most of the patients present with history of lymphadenopathy; but our patient had no lymphadenopathy. De wolff et al. [12] described a case of malignant melanoma presented with extreme leucocytosis, however our patient complete hemogram showed bicytopenia and leukoerythroblastic blood picture.

Bone marrow involvement mostly presents with pancytopenia but our patient had normal white blood cell count with mild left shift. In melanoma patient, primary site might get regressed over an extent of time. In melanoma, partial regression is commonly observed than complete regression. 5-15% cases of metastatic melanoma present with unknown primary. In many of these cases either primary tumor has regressed completely or primary tumor would be in the internal organs. Often amelanotic variant of malignant melanoma metastasizes to bone marrow and cause disseminated disease [13]. But in our case the conclusion is straightforward as tumour cells or macrophages having melanin pigment. On the other side, differential diagnosis of amelanotic includes tumors melanoma like poorly differentiated carcinoma, lymphoma, and small round cell tumours. Spindle cell melanomas are also there, which are comprising of spindle shaped cells. On morphological basis, it is challenging to do a definite diagnosis without help of IHC markers. Immunohistochemistry study is beneficial in confirming diagnosis of malignant melanoma. IHC markers mostly comes positve in melanoma are microphthalmia transcription factor, tyrosinase, S-100, HMB-45, vimentin and melan-A [14]. Out of these many markers HMB-45 is definitive marker of melanoma [15]. Definitive diagnosis of our case is done by its histomorphology along with immunohistochemistry.

4. CONCLUSION

Bone marrow involvement by malignant melanoma is rare but without any primary site evident is much a rarer entity. It is very necessary for clinicians to know about progression of disease, clinical manifestations of distant and metastatic malignant melanoma without any known primary. So that they can order proper investigations for early definitive diagnosis and proper management.

Early diagnosis and treatment of malignant melanoma is necessary to provide better patient care.

CONSENT

As per international standard or university standard, patient(s) written consent has been collected and preserved by the author(s).

ETHICAL APPROVAL

As per international standard or university standard written ethical approval has been collected and preserved by the author(s).

COMPETING INTERESTS

Authors have declared that no competing interests exist.

REFERENCES

- 1. Rigel DS, Friedman RJ, Kopf AW. The incidence of malignant melanoma in the United States: Issues as we approach the 21st century. J Am Acad Dermatol. 1996; 34:839-847.
- de la Monte SM, Moore GW, Hutchins GM. Patterned distributionof metastases from malignant melanoma in humans. Cancer Res. 1983;43(7):3427-33.
- Anbari KK, Schuchter LM, Bucky LP, Mick R, Synnestvedt M, Guerry D, Hamilton R, Halpern AC. Melanoma of unknown primary site: Presentation, treatment, and prognosis – A single institution study. University of Pennsylvania Pigmented Lesion Study Group. Cancer. 1997 May 1;79(9):1816-21.
- 4. Baab GH, McBride CM. Malignant melanoma: The patient with an unknown site of primary origin. Arch Surg. 1975; 110(8).
- Chang P, Knapper WH. Metastatic melanoma of unknown primary. Cancer. 1982 Mar 15;49(6):1106-11.
- 6. Brown D, Boniuk M, Font RL. Diffuse malignant melanoma of iris with metastases. Surv Ophthalmol. 1990;34(5).
- Tuncer I, Paydas S, Cos ar EF, Ersöz C. Metastatic malignant melanoma in bone marrow: Importance of aspiration cytology. Turkish Journal of Cancer. 1994;24:168-170.
- 8. Bhagwati N, Seno R, Dutcher JP, Oleksowicz L. Fulminant metastatic melanoma complicated by a microangiopathic hemolytic anemia.

Hematopathol Mol Hematol. 1998;11(2): 101-8.

- Serrier C, Lesesve JF. Metastatic malignant melanoma in the bone marrow. Blood. 2013;121:721. DOI:10.1182/blood-2012-09-454546
- Savage RA, Lucas FV, Hoffman GC. Melanoma in marrow aspirates. Am J Clin Pathol. 1983;79:268-269. DOI:10.1093/ajcp/79.2.268
- Spiller SE, Hawkins DS, Finn LS, Sze RW, Sybert V. Metastatic malignant melanoma presenting as pancytopenia in a three year-old boy. Pediatr Blood Cancer. 2005; 45(1):60-3.
- 12. de Wolff JF, Planken EV, den Ottolander GJ. Extreme leucocytosis and splenomegaly in metastasised melanoma. Neth J Med. 2004;62(5):164-7.
- Villarrubia J, de Misa RF, Escribano L, Bellas C, Velasco JL. Amelanotic bone marrow infiltration secondary to pigmented malignant melanoma. J Dermatol. 1995;22: 620-2.
- Yaziji H, Gown AM. Immunohistochemical markers of melanocytic tumors. Int J Surg Pathol. 2003;11(1):11-5.
- Bacchi CE, Bonetti F, Pea M, Martignoni G, Gown AM. HMB-45: A review. Appl Immunohistochem. 1996;4:73-85.

© 2023 Kumari et al.; This is an Open Access article distributed under the terms of the Creative Commons Attribution License (http://creativecommons.org/licenses/by/4.0), which permits unrestricted use, distribution, and reproduction in any medium, provided the original work is properly cited.

Peer-review history: The peer review history for this paper can be accessed here: https://www.sdiarticle5.com/review-history/103198