# Archives of Current Research International

#### Archives of Current Research International

Volume 24, Issue 6, Page 1-4, 2024; Article no.ACRI.119567 ISSN: 2454-7077

## Surgical Management of Perianal Adenoma: A Case Report of Two Dogs

### Sandeep Saharan a, Anju Poonia b\*, Sachin b, Amit Kumar b, Maneesh Sharma b and Deepak Kumar Tiwari b

<sup>a</sup> Veterinary Clinical Complex, India.

<sup>b</sup> Department of Veterinary Surgery and Radiology, College of Veterinary Sciences, LUVAS, Hisar, Haryana-125004, India.

#### Authors' contributions

This work was carried out in collaboration among all authors. All authors read and approved the final manuscript.

#### Article Information

DOI: https://doi.org/10.9734/acri/2024/v24i6758

Open Peer Review History:

This journal follows the Advanced Open Peer Review policy. Identity of the Reviewers, Editor(s) and additional Reviewers, peer review comments, different versions of the manuscript, comments of the editors, etc are available here:

https://www.sdiarticle5.com/review-history/119567

Received: 27/04/2024 Accepted: 03/07/2024 Published: 04/07/2024

Case Report

#### **ABSTRACT**

An eight and five years old intact male dogs presented with the history of straining, licking and scooting in the perianal region. This was noticed about five and two months respectively, prior presentation. Clinical examination revealed a circumscribed mass of 2 cm diameter in the Rottweiler dog and 7 cm in the non-descript dog in the perianal region. Haemato-biochemical parameters showed relative neutrophillia and anemia whereas survey radiography of lateral thorax revealed no metastasis. Surgical resection of the mass was done under general anesthesia. Histopathology revealed the growths as perianal adenoma. There was no reoccurrence, during the three months follow up of both dogs post surgery.

Keywords: Dog; Perianal adenoma; surgical management.

\*Corresponding author: Email: anjupooniavs @gmail.com;

Cite as: Saharan, Sandeep, Anju Poonia, Sachin, Amit Kumar, Maneesh Sharma, and Deepak Kumar Tiwari. 2024. "Surgical Management of Perianal Adenoma: A Case Report of Two Dogs". Archives of Current Research International 24 (6):1-4. https://doi.org/10.9734/acri/2024/v24i6758.

#### 1. INTRODUCTION

Perianal region of the dog is frequently affected with three types of glandular tumours; apocrine gland tumour of anal sacs, circumanal, perianal or hepatoid tumours and anal gland tumours. The incidence of perianal adenoma is about 9-18% of all skin tumors and accounts for the third most prevalent tumour in male dogs [1]. The most commonly affected breeds are Cocker Spaniel, Pekingese, Beagle, Siberian husky, Bulldog and Samoyed [2]. There can be reduction in re-occurence up to 95% of adenomas and hyperplasia cases after castration at the time of surgical excision [3]. The present study reports the occurrence of perianal adenoma in intact Rottweiler and non-descript dog and their surgical management.

#### 2. CASE PRESENTATION

An eight years old non-descript intact male dog weighing 8 kg and a five years old intact Rottweiler dog, weighing 22 kg were brought with history of swelling in the perianal region since last five months and two months, respectively. The dogs had the history of constant straining, licking and scooting on the perineal region. The mass was reported to have increased gradually from initial peanut size. On clinical examination, the dogs were apparently healthy with slightly pale mucous membrane but all vital parameters were within normal range. Hematology revealed relative neutrophillia and anemia. Palpation of perianal growth in Rottweiler revealed sessile. circumscribed mass of 2 cm in diameter (Fig. 1A) However, it was firm, encapsulated round mass of 7cm in diameter in the non-descript dog (Fig. 1B) on the lateral side of the anus. Chest radiography was negative for metastasis.

The dogs were anaesthetized with balanced anaesthetic protocol with pre-medication using atropine at 0.04 mg/kg IM and Midazolam at 0.2mg/kg IM. Induction was done with propofol at 4mg/kg IV. Maintenance of anaesthesia was done with Isoflurane at 1-2% with oxygen with flow rate of 50 ml/kg. The surgical site was aseptically prepared and an anal plug was placed prevent intra-operative to contamination. A circular incision was made around the tumor mass and fascia separated. The masses were resected and blood vessels were ligated using polyglactin 910 (Fig. 2). Skin was opposed using interrupted horizontal mattress. Pre-scrotal castration was the carriedout in both dogs.

Resected masses were sent to histoptathology laboratory, where it was confirmed as a hepatoid gland tumor or perianal adenoma. There was presence of neoplastic cells arranged in cords pattern which resembled hepatocytes. neoplastic cells were polyhedral with centrally located ovoid, vesicular nucleus; enclosing acentrally placed nucleoli with eosinophilic cytoplasm. Single cell laver thickened basaloid cells were also present in the periphery. These cords are separated by interlobular with abundant stroma, inflammatory cells and congested blood vessels (Fig. 3 A-C).

Post operative medication with ceftriaxone with sulbactum at 5mg/Kg body weight and Meloxicam as analgesic at 0.2mg/kg body weight intramuscularly was administered for five days in both cases. Sutures were removed on 14th post operative day. The dogs showed uneventfully recovery, three months post operative follow-up, that revealed non-reoccurrence in both cases.

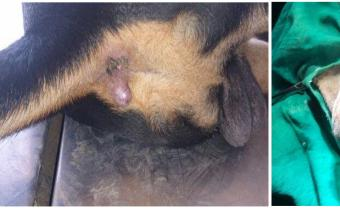

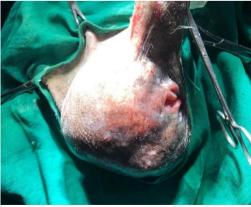

Fig. 1. Photograph showing small (A) and large (B) round growth/mass in perianal region

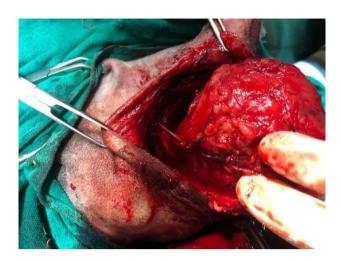

Fig. 2. Photograph showing surgical excision of round mass

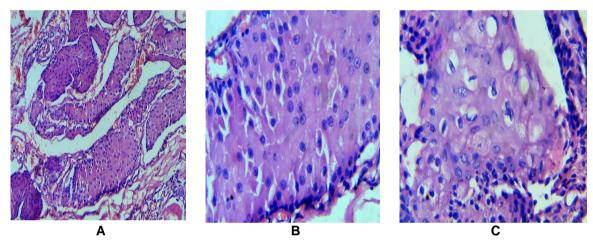

Fig. 3. Photomicrograph showing presence of neoplastic cells arranged in cords pattern which resembled like hepatocytes. The neoplastic cells were polyhedral and centrally located ovoid, vesicular nucleus, centrally placed nucleoli and eosinophilic cytoplasm

#### 3. DISCUSSION

Hepatoid gland tumor/ Perianal adenoma is slowgrowing benign tumour that develops from sebaceous gland cells in the perianal region. Petterino et al. [4] stated that testosterone stimulates the tumorous cells. Castration was done to prevent reocurrence in both cases, this might have contributed to the positive outcome obtained in this case report. The surgery was done immediately to minimize chances of metastasis, however, Hayes and Wilson [5], recommend easy excision one or two months post-castration, as the mass shrinks due to low level of testosterone. The growth appeared as Shelley [6] documented single, however, numerous masses, diffuse, relatively flat sheets of sebaceous tumour cells, or any combination of these. Although, benign lesions were rarely adherent to surrounding tissues, however, they may ulcerate and become infected [7]. Faecal incontinence may be seen postoperatively if tumour occupies more than half the circumference of anal sphincter [8]. No such complication was seen in the present study upto three months of follow up. The tumours could be removed using cryotherapy if size is small as reported by Liska and Withrow [9]. Tozon et al. [10] also reported that, hepatoid adenoma and epithelioma can effectively be removed using electro-chemotherapy with 93.9% success rate [11].

#### 4. CONCLUSION

Perianal adenomas have excellent prognosis if surgically removed, however, their malignant equivalent has worse prognosis due to challenges with local reoccurrence and metastasis.

#### **DISCLAIMER (ARTIFICIAL INTELLIGENCE)**

Author(s) hereby declare that NO generative Al technologies such as Large Language Models (ChatGPT, COPILOT, etc) and text-to-image generators have been used during writing or editing of manuscripts.

#### **COMPETING INTERESTS**

Authors have declared that no competing interests exist.

#### **REFERENCES**

- Bray J. Tumours of the perianal region. Dobson JM. Lascelles BDX, Eds.; BSAVA Manual of Canine and Feline Oncology: Birmingham, UK. 2011;223–228.
- Turek MM, Withrow SJ. Tumors of the gastrointestinal tract. H. Perianal tumors. In: Small Animal Clinical Oncology. 4<sup>th</sup> Edn. St. Louis, Mo: Saunders Elsevier. 2007;503-510.
- 3. Brodzki A, Łopuszyński W, Millan Y, Tatara MR, Brodzki P, Kulpa K, Minakow N. Androgen and estrogen receptor expression in different types of perianal gland tumors in male dogs. Animals. 2021;11:875.
- 4. Petterino C, Martini M, Castagnaro M. Immunohistochemical detection of growth hormone (GH) in canine hepatoid

- gland tumors. J. Vet. Med. Sci. 2004;66: 569-72.
- Hayes HM, Wilson GP. Hormonedependent neoplasms of the canine perianal gland. Cancer Res. 2008; 37:2068–2071.
- 6. Shelley BA. Use of the carbon dioxide laser for perianal anal and rectal surgery. *Vet Clin. North* Am. Small Anim. Pract. 2002;32:621-37.
- 7. Jakab C, Rusvai M, Szabo Szabara A, Kulka J. Expression of the claudin-4 molecule in benian and malignant canine hepatoid gland tumours. Acta Vet Hung. 2009;57(4):463-475.
- 8. Goldschmidt MH, Shofer FS. Skin tumors of the dog and cat. Oxford: Butterworth, Heinemann. 2004;1–103.
- 9. Liska WD, Withrow SJ. Cryosurgical treatment of perianal gland adenomas in the dog. J Am Anim Hosp Assoc. 1978;14:457–463.
- Tozon N, Kodre V, Juntes P, Sersa G, Cemazar M. Electrochemotherapy is highly effective forthe treatment of canine perianal hepatoid adenoma and epithelioma. Acta Veterinaria. 2010;60(2-3):285-302,
- Morris J, Dobson J. Small Animal Oncology. 1<sup>st</sup> Edn. UK: Blackwell Science. 2001;135–137.

**Disclaimer/Publisher's Note:** The statements, opinions and data contained in all publications are solely those of the individual author(s) and contributor(s) and not of the publisher and/or the editor(s). This publisher and/or the editor(s) disclaim responsibility for any injury to people or property resulting from any ideas, methods, instructions or products referred to in the content.

© Copyright (2024): Author(s). The licensee is the journal publisher. This is an Open Access article distributed under the terms of the Creative Commons Attribution License (http://creativecommons.org/licenses/by/4.0), which permits unrestricted use, distribution, and reproduction in any medium, provided the original work is properly cited.

Peer-review history:
The peer review history for this paper can be accessed here:
https://www.sdiarticle5.com/review-history/119567