

Journal of Cancer and Tumor International

Volume 13, Issue 3-4, Page 53-64, 2023; Article no.JCTI.112394 ISSN: 2454-7360

# Immunohistochemical Expression of XIAP in Mucoepidermoid Carcinoma

# Aya A. Aziza Alsaiedy <sup>a\*</sup>, Heba Ahmed Elhendawy <sup>a</sup>, Rehab Talaat Hassabo <sup>b</sup> and Azza A. El-Sissi <sup>a</sup>

<sup>a</sup> Oral Pathology Department, Faculty of Dentistry, Mansoura University, Egypt.
 <sup>b</sup> Pathology Department, Faculty of Medicine, Mansoura University, Egypt.

# Authors' contributions

This work was carried out in collaboration among all authors. All authors read and approved the final manuscript.

#### Article Information

DOI: 10.9734/JCTI/2023/v13i3-4240

#### **Open Peer Review History:**

This journal follows the Advanced Open Peer Review policy. Identity of the Reviewers, Editor(s) and additional Reviewers, peer review comments, different versions of the manuscript, comments of the editors, etc are available here: https://www.sdiarticle5.com/review-history/112394

Original Research Article

Received: 24/10/2023 Accepted: 29/12/2023 Published: 30/12/2023

# ABSTRACT

**Objective:** The X-linked inhibitor of apoptosis protein (XIAP) immunohistochemical expression was employed to assess the anti-apoptotic activity of mucoepidermoid carcinoma (MEC) in relation to different clinicopathological variables to understand if XIAP immunoexpression could reflect the histologic grade and the biologic activity and prognosis in MEC patients.

**Materials and Methods:** A retrospective study was accomplished on 16 MEC cases. The worked MEC cases involved the three histologic grades, low, intermediate, and high. Assessement of XIAP immunoexpression was made in relation to different clinicopathological parameters. The analysis of data was done by Pearson's Chi-square test. Pearson correlation co-efficiency test was used to test the association between the different variables. The P-value <0.05 was considered to be statistically significant.

**Results:** There were statistically significant differences in XIAP immunoexpression in relation to the following parameters; the TNM clinical stage (P=0.036), and the histologic grade (P=0.008). Conversely, the immunoexpression of XIAP was not significantly correlated with patients' age (P=0.141), patients' gender (P= 0.471), and the anatomical site of the tumor (P=0.827) in MEC cases.

<sup>\*</sup>Corresponding author: Email: ayaaaaaa95@gmail.com;

**Conclusion:** The immunoexpression of XIAP correlates with histologic grading of MEC. Additionally, XIAP immunoexpression reflects the clinical and biological behavior of MEC.

Keywords: Immunohistochemical expression; anti-apoptotic activity; mucoepidermoid carcinoma.

# ABBREVIATIONS

- MSGTs : Malignant Salivary Gland Tumors
- SGCs : Salivary Gland Carcinoma
- MEC : Mucoepidermoid Carcinoma
- IHC : Immunohistochemistry
- XIAP : X-linked Inhibitor of Apoptosis
- MSGs : Major Salivary Glands

# 1. INTRODUCTION

The biology and clinical behavior of malignant salivary gland tumors (MSGTs) vary widely, indicating their heterogeneity [1]. Since salivary gland tumors have a wide range of morphological characteristics and many overlapping signs, they are among the most challenging cases in diagnostic pathology [2]. The most frequent MSGT, accounting for over 50% of cases, is mucoepidermoid carcinoma (MEC) [3,4]. MEC's biological behavior varies from beina comparatively indolent (low grade) to being clinically aggressive (high grade). The prognosis for MEC varies significantly and is mostly based on the tumor's pathological grade [5,6].

Salivary gland carcinomas' (SGCs) histologic grading has been demonstrated to be a reliable indicator of the tumors' behavior and to be important in therapy optimization. It is not advisable to apply universal grading standards to SGCs because they typically exhibit intrinsic New tools biological behavior [5,7]. for immunohistochemical (IHC) diagnosis and prognostication, such as cell-proliferation markers, anti-apoptotic proteins, myoepithelial matrix metalloproteinases, antigens. steroid receptors, growth factors, and their receptors, have been combined with recent developments in histopathological classification. These have increased our options for treating a range of SGCs with more targeted therapies [8,9,10]. Trials aimed at supplying more clues and indications regarding the identification of proteins that regulate biological processes like mitosis are therefore necessary for more accurate assessment and, as a result, contribute to improved management approaches [8,11].

Tumorigenesis involves a loss of balance between regulators of cell proliferation and

apoptosis [12,13]. Apoptotic cell death plays an physiological important role in normal development and tissue homeostasis. Dysregulation of apoptosis has been implicated in carcinogenesis, tumor progression, and resistance of tumor cells to chemotherapy [14]. XIAP is considered the most potent IAP as it inhibits caspases 3, 7, and 9, thereby blocking both the intrinsic (mitochondria-mediated) and extrinsic (death receptor-mediated) apoptotic pathwavs [15.16]. The present research hypothesized that the level of XIAP immunoexpression might correlate with the biological characteristics of MEC cases as a apoptosis. measure Therefore. we of investigated XIAP immunoexpression in MEC cases in relation to clinicopathological factors of prognostic importance to clue the importance of this protein in predicting the biologic activity of MECs [17],

# 2. MATERIALS AND METHODS

The current work is a retrospective study, for which a total of 16 paraffin tissue blocks of MEC cases. All the included cases had a confirmed histopathological diagnosis of MEC by examining hematoxylin and eosin stained tissue sections. The selected cases had received surgical treatment, hadn't received any form of adjuvant therapy before their surgery, had arisen from both major and minor salivary glands, and had complete clinical records. Cases that had insufficient or inoperable biopsy specimens, or missing medical, clinical, or follow-up records were excluded from the study. The current work included 16 cases of MEC cases which were categorized into three histologic grades (low, intermediate, and high grade) following the criteria of Modified Healey classification [18].

Tissue blocks and records belongs to the studied cases were obtained from the archive of Oncology unit of Oncology Center, Faculty of Medicine, Mansoura University.

# 2.1 Immunohistochemistry

From each paraffin block sections of fourmicrons thickness were cut. Tissue sections were mounted on D.P.X (a mixture of distyrene, a plasticizer, and xylene). Rehydration of the slides with varying alcohol and water concentrations comes after deparaffinization. The slides were stored in the microwave for ten minutes in a 0.01 M citric acid buffer (pH = 6.0) for antigen retrieval. Slides were incubated in methanol containing 3% H2O2 for 15 minutes to inactivate endogenous peroxidase. After that, they were rinsed with distilled water.

Applying the primary antibody to XIAP and a rabbit polyclonal antibody against humans, which comes in a vial with 20  $\mu$  of ready-to-use antibodies Abclonal Technology. The streptavidin-biotin complex technique and an overnight incubation period at 4°C were used to carry out the immunoreaction.

Sections of kidney cancer were stained at the same batch and under the same conditions to serve as a positive control of the reaction with the employed antibody (XIAP). Negative control slides were produced by substituting plain PBS for the principal antibody. All specimens were evaluated and scored independently by three experienced pathologists, then a mean was calculated to get a final score. All staining was scored in epithelial cells but not in stromal cells or inflammatory cells.

Cytoplasmic and nuclear staining of XIAP was scored by a conventional four-tiered semiquantitative scoring method described by Xu YC et al [19]. Staining intensity was graded on a semiquantitative scale (1+, weak; 2+, moderate; and 3+, strong). The extent of staining was scored as 0 (less than 5%); score 1, focal (6–25 %); score 2, multifocal (26–50%); score 3, regional (51–75 %); and score 4, diffuse (76–100 %). Next, stain intensity was multiplied by the extent of the stain, and the cut-off was set as follows: scores 0-2 negative, 3-5 weak, 6-8 moderate, and greater than or equal to 9 strong.

# **2.2 Statistical Analysis**

In order to identify any potentially significant differences or correlations between the various variables, the study's findings were statistically examined. The Statistical Package of Social Science (SPSS) version 22 program and the Excel program were used to perform the statistical analysis of the data. For quantitative data, the mean (+/-) Standard Deviation (SD) was used to describe the data; for qualitative data, frequency and proportion were used. The data was analyzed using Pearson's Chi-square test. To examine the relationship between the various variables, the Pearson correlation coefficiency test was employed. A P-value of less 0.05 was considered statistically than significant.

# 3. RESULTS

The presently studied MEC group (16 cases) was comprised of three males (18.75%) and 13 females (81.25%) with a mean age of 61 years, ranging from 37 to 76 years. Most of MEC cases were presented in the major salivary glands (87.5%), particularly the parotid. The reported clinical stage in most (81.25%) of the MEC group was among the stage groups III (11/16), while the rest of the cases were equally distributed among stage I (3/16) and II (2/16). Clinical characteristics of the worked MECs are illustrated in Table 1.

MEC (n=16 cases)			
Patient's ages	Mean±SD	61.44 ±5	
-	Minimum	37	
	Maximum	76	
Clinical parameters	Groups	Number of cases	%
Gender	Male	3	18.75
	Female	13	81.25
Site	Major SG	14	87.5
	Minor SG	2	12.5
TNM stage	I	3	18.75
-	111	11	68.75
	IV	2	12.5
TNM stage groups	I	3	18.75
	III and IV	13	81.25

#### 3.1 Clinical and Pathological Characteristics of the Worked MECs in Relation to XIAP Expression

XIAP IHC presented nuclear and cytoplasmic expression in the majority of the worked MECs. Upon correlating XIAP immunoexpression with different clinical parameters, Pearson's chisquare test revealed significant differences in its expression concerning the following parameters; the TNM clinical stage of MEC (P=0.036), and the histologic grade (P=0.008) of MECs. Conversely, the immunoexpression of XIAP was not significantly correlated with patients' ages (P=0.141), patients' gender (P= 0.471), and the anatomical site of the tumor (P=0.827).

Regarding age Patients who were older than 61 years showed equal expressions of 33.3% between weak (2 cases), moderate (2 cases), and strong (2 cases) XIAP expression while younger patients (< 61 years old) had moderate (6 cases, 60%) and strong (4 cases, 40%) XIAP expression. (Pearson's chi-square test, P= 0.141, Table 2). There was no statistically significant difference in XIAP expression in MEC between the two age groups (P=0.141).

Regarding patients' gender of MEC cases, Pearson's Chi-square test revealed no

statistically significant difference in XIAP expression between males and females. Males presented moderate (one case, 33.3%) cases. strona (2 66.7%) XIAP to expressions, while females showed weak (2 cases, 15.4%), moderate (7 cases, 53.8), and strong (4 cases, 30.8%) XIAP expressions (Table 3).

According to the anatomical site of involvement, there were no statistically significant differences in XIAP immuno-expression considering the different sites of MECs using the Pearson Chi-square test (P=0.82, Table 4).

Moreover, the worked MEC cases that had an advanced clinical stage (III and IV) demonstrated significantly high XIAP immuno-expression. All the worked stage IV cases showed moderate (1 case, 50%) to strong (1 case 50%) XIAP expressions. Stage III showed moderate (6 cases, 54.5%) to strong (5 cases, 45.5%) XIAP expressions. Oppositely, all stage I cases showed weak (2 cases, 66.7%), and moderate (one case, 33.3%). Pearson's chi-square test demonstrated a high statistically significant difference in XIAP expression among the different TNM clinical stages in MEC (P=0.036, Table 5).

			XIAP final score			Total	Pearson`s
			weak	Moderate	Strong	_	X2
MEC age groups	< or = 61 Years	Count % within MEC	0	6	4	10	0.141
0		age groups	0.0%	60.0%	40.0%	100.0%	
	> 61	Count	2	2	2	6	
	years	% within MEC age groups	33.3%	33.3%	33.3%	100.0%	
Total		Count	2	8	6	16	
		% within MEC age groups	12.5%	50.0%	37.5%	100.0%	

# Table 2. XIAP IHC expression in relation to age

Table 3. XIAP IHC expression in relation to gender

			XIAP final score			Total	Pearson`s
			weak	Moderate	Strong		X2
MEC gender	Male	Count	0	1	2	3	0.0471
groups		% within MEC gender groups	0.0%	33.3%	66.7%	100.0%	
	Female	Count	2	7	4	13	
		% within MEC gender groups	15.4%	53.8%	30.8%	100.0%	
Total		Count	2	8	6	16	
		% within MEC gender groups	12.5%	50.0%	37.5%	100.0%	

			Х	IAP final scor		Pearso	
			weak	Moderate	Strong	Total	n`s X2
MEC site	Major SG	Count	2	7	5	14	0.827
groups	-	% within MEC site					
		groups	14.3%	50.0%	35.7%	100.0%	
	Minor SG	Count	0	1	1	2	
		% within MEC site	0.0%	50.0%	50.0%	100.0%	
		groups					
Total		Count	2	8	6	16	
		% within MEC site	12.5%	50.0%	37.5%	100.0%	
		groups					

#### Table 4. XIAP IHC expression in relation to the anatomical site

#### Table 5. XIAP IHC expression in relation to TNM stage in MEC

			Х	XIAP final score			Pearson`s
			weak	Moderate	Strong	_	X2
MEC TNM	stage	Count	2	1	0	3	
stages	I	% within MEC TNM stages	66.7%	33.3%	0.0%	100.0%	0.036
	stage	Count	0	6	5	11	
	III	% within MEC TNM stages	0.0%	54.5%	45.5%	100.0%	
	stage	Count	0	1	1	2	
	IV	% within MEC TNM stages	0.0%	50.0%	50.0%	100.0%	
Total		Count	2	8	6	16	
		% within MEC TNM stages	12.5%	50.0%	37.5%	100.0%	

# 3.2 Pathological Characteristics of the Worked MECs in Relation to XIAP Expression

Mucoepidermoid carcinoma of the current work was characterized by the presence of variable proportions of three types of cells; mucoussecreting cells, epidermoid cells, and intermediate cells. This group was classified into three histologic grades (low, intermediate, and high) following the criteria of Modified Healey classification [18]. The greater number of MEC cases was represented in the high grade (10 cases, 62.4%), while the low and intermediate grades of MECs were represented in three cases for each grade (18.8%). Grading of MEC revealed variation according to the relative number of cystic spaces, the relative proportion of the constituent cells, and the degree of cellular atypia. Low-grade carcinomas demonstrated numerous cystic spaces that were filled with mucin, increased proportion of mucous-secreting cells, and decreased cellular atypia. On the other hand, high-grade carcinomas demonstrated solid proliferation of cells, increased proportion of epidermoid cells, and marked cellular atypia. The histopathologic picture of intermediate-grade carcinoma was in the midway between low-grade and high-grade carcinomas (Figs. 1-4).

Regarding the MEC histologic grade, there was a strong positive correlation of XIAP expression with the MEC histologic grade (P=0.008). Two cases (66.7%) of the low-grade MEC showed weak XIAP expression (Fig. 5). All the worked intermediate-grade MEC (3 cases) showed moderate XIAP expression (Fig. 6). More than half (60%) of the high-grade showed strong expression (Fig. 7). Using Pearsons' chi-square test (P=0.008) revealed a high statistically significant difference in XIAP IHC expression among the different MEC histologic grades. Moreover, a strong positive correlation was detected between XIAP expression and MEC histologic grade (Pearson's R = 0.000, Tables 6, 7).

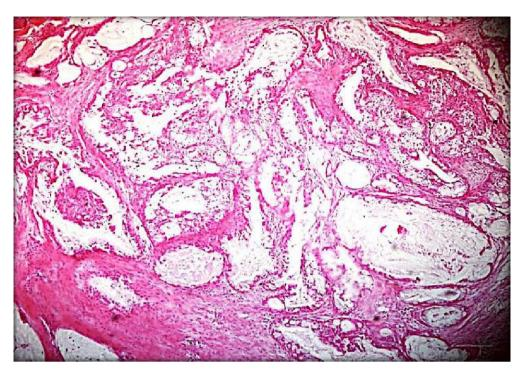

Fig. 1. Low-grade mucoepidermoid carcinoma shows multiple cystic spaces filled with mucin (H&E x 200)

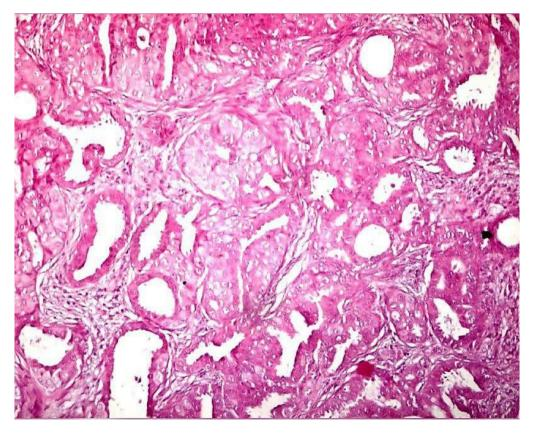

Fig. 2. Intermediate-grade mucoepidermoid carcinoma shows nests of epidermoid cells, a few small-sized cystic cavities, and numerous sheets of intermediate cells in the connective tissue background (H&E x 200)

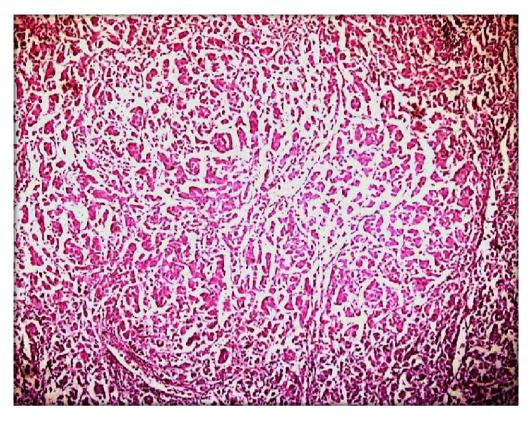

Fig. 3. High grade mucoepidermoid carcinoma reveals minimal cystic spaces, solid nests of epidermoid cells with marked cellular atypia (H&E x 100)

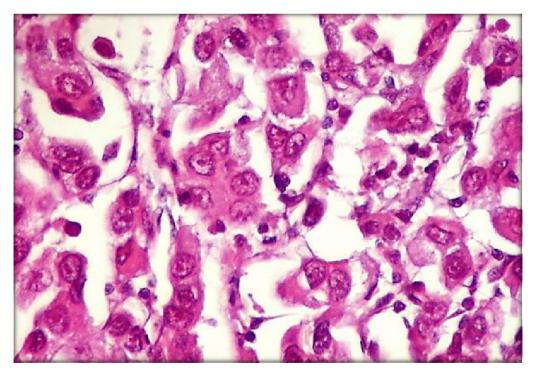

Fig. 4. High-grade mucoepidermoid carcinoma reveals minimal cystic spaces, and solid nests of epidermoid cells with marked cellular atypia (H&E x 400)

MEC histologic grade (n=16)	Х	IAP final sco	% of	Pearson X <sup>2</sup> /	
	Weak	Moderate	Strong	Total	P value
Low-grade MEC (n=3)	2(66.7%)	1(33.3%)	0	18.75%	0.008
Intermediate grade MEC (n=3)	0	3(100%)	0	18.75%	
High-grade MEC (n=10)	0	4(40%)	6(60%)	62.5%	
Total (n=16)	2(12.5%)	8(50%)	6(37.5%)	100%	

# Table 6. XIAP expression in relation to the MEC histologic grade

Significance is reached when P value  $\leq 0.05$ .

#### Table 7. Correlation of XIAP expression with MEC histologic grade

		Value	Asymp. Std. Error <sup>a</sup>	Approx. T <sup>b</sup>	Approx. Sig.
Interval by interval	Pearson's R	0.725	0.091	3.943	0.001°
Ordinal by ordinal n of Valid Cases	Spearman Correlation	0.782 16	0.081	4.692	0.000 <sup>c</sup>

Pearsons R<0.5 (weak positive correlation), R=0.5-0.7 (moderate positive correlation), R>0.7 (strong positive Correlation)

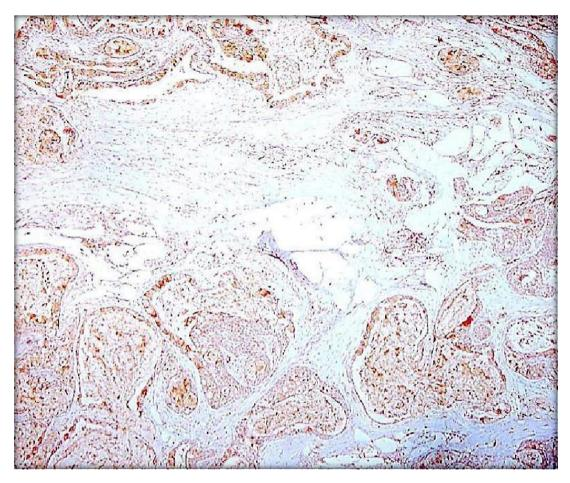

Fig. 5. Low-grade MEC reveals weak XIAP expression (ABC- DAB, X250)

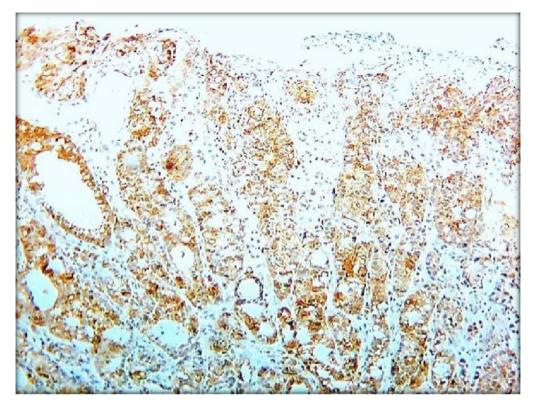

Fig. 6. Intermediate grade MEC reveals moderate XIAP expression (ABC- DAB, X250)

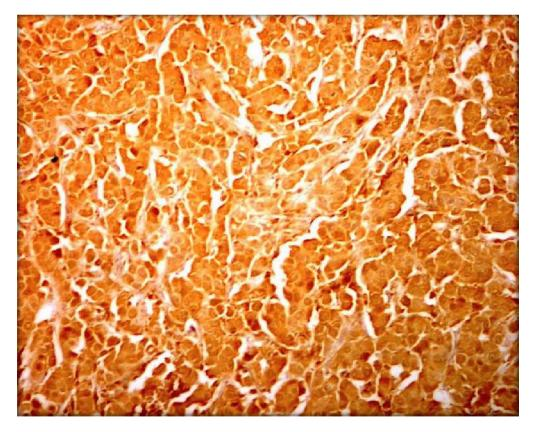

Fig. 7. High grade MEC reveals strong XIAP expression (ABC- DAB, X250)

#### 4. DISCUSSION

Malignant salivary gland tumors are heterogeneous with significant morphological diversity and variable biology and clinical behavior [2] The current work investigated the tissue level of XIAP by immunohistochemistry in 16 MEC cases in a trial to understand if XIAP immunoexpression is relevant to the histologic grading, biologic activity, and progression of mucoepidermoid carcinoma. In terms of patient's age, the mean age of the worked MEC cases was 61.44 years with almost 56.7% of the worked cases being older than 37 years. The research conducted by Binmadi et al. [20] and Atallah et al. [21] revealed a comparable age range [20,21]. Regarding the anatomical location of the tumor, major salivary glands particularly the parotid gland presentation formed the majority of the currently studied MEC cases (87.5%). This result was consistent with earlier researches [22,23].

About 81.25% of handled MEC cases were discovered in advanced clinical stages (III and IV) according to TNM clinical staging. This aspect was previously discussed because the bulk of the cases under investigation were related to the parotid major salivary gland, which is known for having intra-glandular lymph nodes that may serve as a site for nodal metastasis [24]. Further support for this interpretation was provided by the currently observed TNM stages I and II among the low-grade MEC patients. Similar results were reported in earlier researches [25,26].

The MEC histologic grade and XIAP expression showed considerable positive correlations (Pearson's R= 0.725 and, P=0.008). This finding was supported by other studies as high XIAP expression was noted in the higher histologic grades of pancreatic cancer [27] and breast ductal carcinomas [28,29]. In contradiction, opposite findings were documented in other studies on breast cancer [19,30]. The high histologic grade of MEC cases of the current study was associated with both high XIAP expression and high clinical TNM stages. This might point to a possible relation between the high XIAP expression and the molecular changes occurring during tumor progression, leading to higher histologic grades. XIAP is an antiapoptotic protein that inhibits cell death, and its overexpression may contribute to the prolonged survival and continued growth of cancer cells,

potentially leading to more aggressive tumor characteristics.

#### **5. CONCLUSION**

Based on the findings, the study concluded that the immunoexpression of XIAP correlates with the histologic grading of MEC. Additionally, XIAP immunoexpression reflects the clinical and biological behavior of MEC.

#### **CONSENT AND ETHICAL APPROVAL**

The present study was approved by IRB and the National Research Ethics Committee following the 1964 Helsinki Declaration and its later amendments (Faculty of Dentistry Ethical Committee, Mansoura University IRB). Informed consent was obtained from all participants involved in the study.

#### **COMPETING INTERESTS**

Authors have declared that no competing interests exist.

#### REFERENCES

- 1. Tranchito Eve, et al. Occult nodal metastasis in major salivary gland malignancy: An update from the National Cancer Database. Oral Oncology. 2022; 128:105829.
- 2. Speight PM, Barrett AW. Salivary gland tumors: diagnostic challenges and an update on the latest WHO classification. Diagnostic histopathology. 2020;26(4):147-158.
- 3. Coleman Madison, et al. Exploring the epidemiology and survival trends in pediatric major salivary gland malignancies: Insights from the national cancer database. Current Oncology 2023; 30(7):6134-6147.
- 4. Tchekmedyian V. Salivary gland cancers. Hematology/Oncology Clinics. 2021; 35(5):973-990.
- Xu, Bin, et al. Critical appraisal of histologic grading for mucoepidermoid carcinoma of salivary gland: Is an objective prognostic 2-tiered grading system possible?. The American Journal of Surgical Pathology. 2023;47(11):1219-1229.
- Shafique K, Zhang PJ, Montone KT, Song S, Livolsi VA, Baloch Z. Pathologic grading of mucoepidermoid carcinomas of the

salivary gland and its effect on clinicopathologic follow- up: an institutional experience. Human Pathology. 2020; 98:89-97.

- Amin MB, Greene FL, Edge SB, Compton CC, Gershenwald JE, Brookland RK, Meyer L, Gress DM, Byrd DR, Winchester DP. The eighth edition AJCC cancer staging manual: Continuing to build a bridge from apopulation-based to a more "personalized" approach to cancer staging. CA: a cancer journal for clinicians. 2017;67(2):93-99.
- Nishida, Haruto, et al. Histopathological aspects of the prognostic factors for salivary gland cancers. Cancers. 2023; 15(4):1236.
- 9. Barnes L, editor. Pathology and genetics of head and neck tumors. IARC; 2005.
- 10. Leivo I. Insights into a complex group of neoplastic disease: advances in histopathologic classification and molecular pathology of salivary gland cancer. Acta Oncologica. 2006;45(6):662-668.
- 11. El-Naggar AK. What is new in the World Health Organization 2017 histopathology classification? Current treatment options in oncology. 2017;18:1-4.
- 12. Ferreira Carlos G, Valk Paul van der, Span Simone W, Ludwig Inge, Smit Egbert F, Kruyt Frank AE, et al. Expression of Xlinked inhibitor of apoptosis as a novel prognostic marker in radically resected non-small cell lung cancer patients. Clin Cancer Res. 2001;7:2468–74.
- Ferreira CG, Van Der Valk P, Span SW, Jonker JM, Postmus PE, Kruyt FAE, Giaccone G. Assessment of IAP (inhibitor of apoptosis) proteins as predictors of response to chemotherapy in advanced non-small-cell lung cancer patients. Annals of Oncology. 2001;12(6):799–805.

Available:https://doi.org/10.1023/A:101116 7113067

- Ramp U, Krieg T, Caliskan E, Mahotka C, Ebert T, Willers R, Gabbert HE, Gerharz CD. XIAP expression is an independent prognostic marker in clear-cell renal carcinomas. Hum Pathol. 2004;35(8):1022–28.
- Schimmer AD, Dalili S, Batey RA, Riedl SJ. Targeting XIAP for the treatment of malignancy. Cell Death Differ. 2006; 13:179–88.

- 16. Holcik M, Gibson H, Korneluk RG. XIAP: apoptotic brake and promising therapeutic target. Apoptosis. 2001;6:253–61.
- Ning Z Rong, Li S, Guo Y Wei, Fang D Ji. Expression and clinical significance of Cox-2 and XIAP in malignant tumors of the salivary gland. Shanghai Kou Qiang Yi Xue = Shanghai Journal of Stomatology. 2014;23(3):317–321.
- Seethala RR. An update on grading of salivary gland carcinomas. Head and neck pathology. 2009;3:69-77.
- Xu YC, Liu Q, Dai JQ, et al. Tissue microarray analysis of X-linked inhibitor of apoptosis (XIAP) expression in breast cancer patients. Med Oncol. 2014;31:764. Available:https://doi.org/10.1007/s12032-013- 0764-8
- Binmadi N, Elsissi A, Elsissi N. Expression of cell adhesion molecule CD44 in mucoepidermoid carcinoma and its association with the tumor behavior. Head & Face Medicine. 2016;12(1):1-5.
- 21. Atallah S, Casiraghi O, Fakhry N, Wassef M, Uro-Coste E, Espitalier F, Sudaka A, Kaminsky MC, Dakpe S, Digue L, Bouchain O. A prospective multicentre REFCOR study of 470 cases of head and neck Adenoid cvstic carcinoma: prognostic epidemiology and factors. European Journal of Cancer. 2020: 1:130:241-249.
- 22. Gao M, Hao Y, Huang MX, Ma DQ, Chen Y, Luo HY, Gao Y, Cao ZQ, Peng X, Yu GY. Salivary gland tumours in a northern population: Chinese 50-year а retrospective study of 7190 cases. International journal of oral and maxillofacial surgery. 2017;46(3):343-349.
- Westergaard-Nielsen M, Godballe C, Eriksen JG, Larsen SR, Kiss K, Agander T, Ulhøi BP, Charabi B, Klug TE, Jacobsen H, Johansen J. Salivary gland carcinoma in Denmark: A national update and followup on incidence, histology, and outcome. European Archives of Oto-Rhino-Laryngology. 2021;278:1179-1188.
- 24. Wang HZ, Cao CN, Luo JW, Yi JL, Huang XD, Zhang SP, Wang K, Qu Y, Xiao JP, Li SY, Gao L. High-risk factors of parotid lymph node metastasis in nasopharyngeal carcinoma: a case-control study. Radiation Oncology. 2016;11:1-7.
- 25. Belulescu IC, Margaritescu C, Dumitrescu CI, DĂguci L, Munteanu C, Margaritescu OC. Adenoid cystic carcinoma of salivary gland: A ten-year single institute

experience. Current Health Sciences Journal. 2020;46(1):56.

- 26. van Weert S, Valstar M, Lissenberg-Witte B, Bloemena E, Smit L, van der Wal J, Vergeer M, Smeele L, Leemans CR. Prognostic factors in acinic cell carcinoma of the head and neck: The Amsterdam experience. Oral Oncology. 2022;1;125: 105698.
- Li S, Sun J, Yang J, Zhang L, Wang L, Wang X, Guo Z. XIAP expression is associated with pancreatic carcinoma outcome. Molecular and Clinical Oncology. 2013;1(2):305–308.
- 28. Jaffer S, Orta L, Sunkara S, Sabo E, Burstein DE. Immunohistochemical

detection of antiapoptotic protein X-linked inhibitor of apoptosis in mammary carcinoma. Human Pathology. 2007; 38(6):864–870.

- 29. de Moraes GN, Delbue D, Silva KL, Robaina MC, Khongkow P, Gomes AR, Maia RC. FOXM1 targets XIAP and Survivin to modulate breast cancer survival and chemoresistance. Cellular Signalling. 2015;27(12):2496–2505.
- Zhang Y, Zhu J, Tang Y, Li F, Zhou H, Peng B, Fu R. X-linked inhibitor of apoptosis positive nuclear labeling: A new independent prognostic biomarker of breast invasive ductal carcinoma. Diagnostic Pathology. 2011;6(1).

© 2023 Alsaiedy et al.; This is an Open Access article distributed under the terms of the Creative Commons Attribution License (http://creativecommons.org/licenses/by/4.0), which permits unrestricted use, distribution, and reproduction in any medium, provided the original work is properly cited.

Peer-review history: The peer review history for this paper can be accessed here: https://www.sdiarticle5.com/review-history/112394